



Title	Long-Term Outcome of Portal Vein Stenting After Pediatric Living Donor Liver Transplantation
Author(s)	Ueno, Takehisa; Toyama, Chiyoshi; Deguchi, Koichi et al.
Citation	Transplantation Proceedings. 2022, 54(2), p. 454-456
Version Type	AM
URL	https://hdl.handle.net/11094/96472
rights	© 2022. This manuscript version is made available under the CC-BY-NC-ND 4.0 license https://creativecommons.org/licenses/by-nc-nd/4.0/
Note	

The University of Osaka Institutional Knowledge Archive : OUKA

<https://ir.library.osaka-u.ac.jp/>

The University of Osaka

(A) Pre stent placement

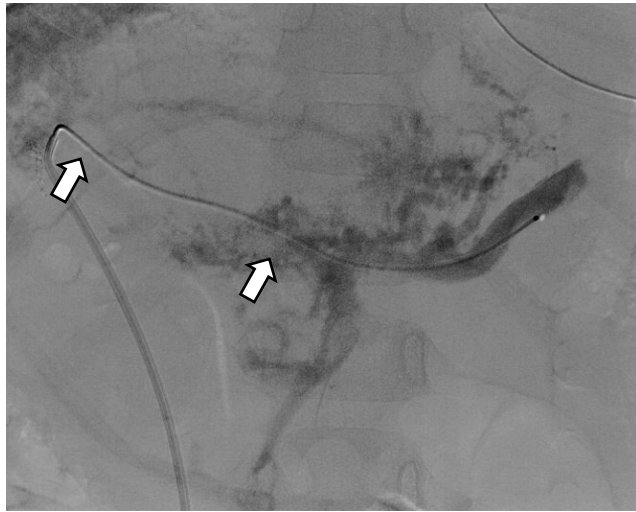

(B) Post stent placement

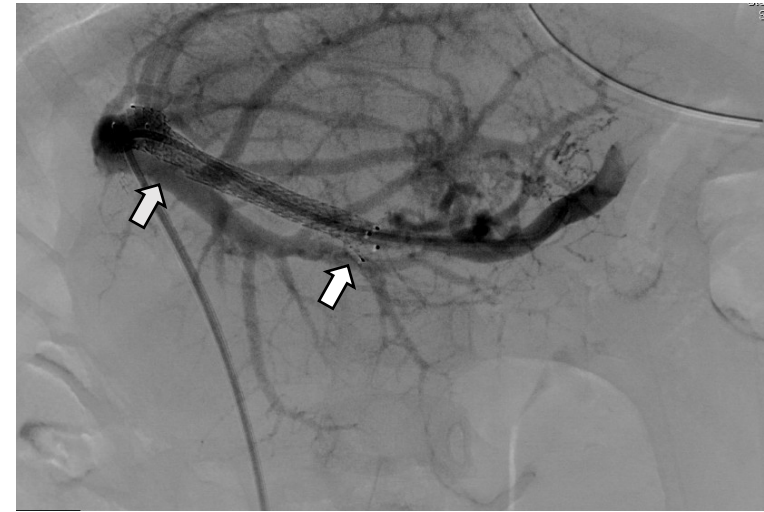

Fig. 1 Angiography at stent placement (Patient 3): (A)Pre stent placement: angiography showed thrombosis between white arrows. (B) Post stent placement: re canalized with stent between white arrows.