

Title	Long-Term Outcome After Tacrolimus-Related Neurotoxicity in Pediatric Living Donor Liver Transplantation
Author(s)	Ueno, Takehisa; Toyama, Chiyoshi; Deguchi, Koichi et al.
Citation	Transplantation Proceedings. 2022, 54(2), p. 468-471
Version Type	AM
URL	https://hdl.handle.net/11094/96474
rights	© 2022. This manuscript version is made available under the CC-BY-NC-ND 4.0 license https://creativecommons.org/licenses/by-nc-nd/4.0/
Note	

Osaka University Knowledge Archive : OUKA

<https://ir.library.osaka-u.ac.jp/>

Osaka University

(a) MRI image



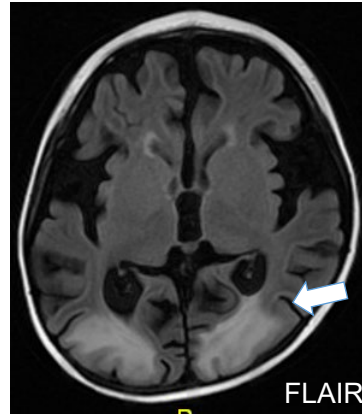

(b) WBC and platelet count



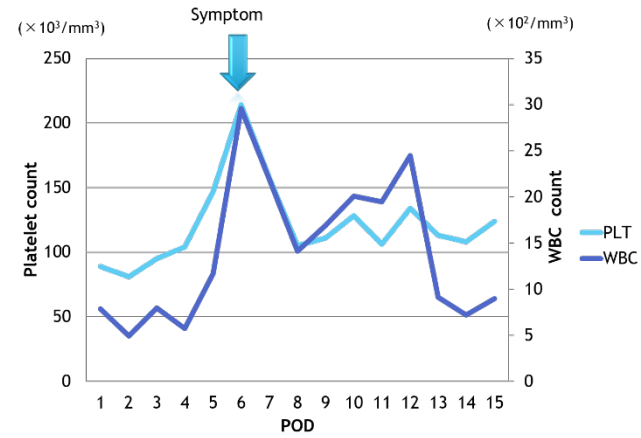

(c) WBC count change



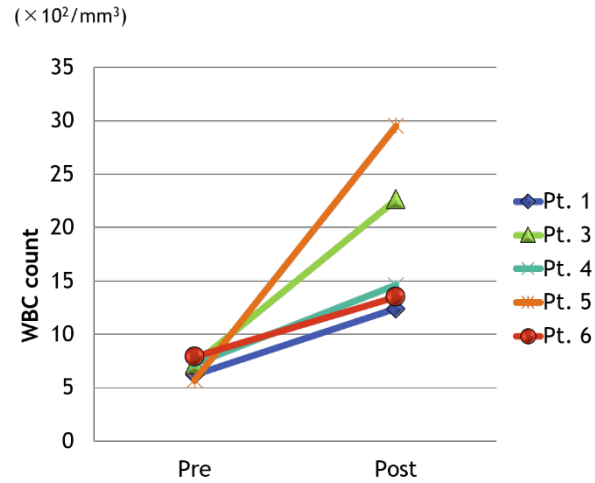

(d) Platelet count change

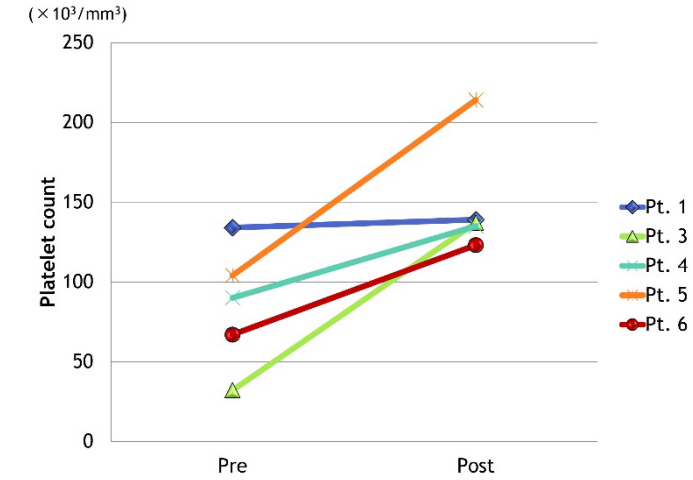

Fig. 1: (a) Magnetic resonance imaging (MRI) showed posterior high intensity in fluid-attenuated inversion recovery (FLAIR) in patient 2. (b) white blood cell (WBC) and platelet count after LDLT in patient 5. (c) WBC count changes between just before the symptoms (Pre) and at the time of the symptoms (Post). . (d) Platelet count changes between just before the symptoms (Pre) and at the time of the symptoms (Post)