



|              |                                                                                                                            |
|--------------|----------------------------------------------------------------------------------------------------------------------------|
| Title        | Salivary Duct Carcinoma of the Parotid Gland Originating from an Epithelial-Myoepithelial Carcinoma: Report of a Rare Case |
| Author(s)    | Hamamoto, Yuichiro; Harada, Hiroshi; Suzuki, Motoyuki et al.                                                               |
| Citation     | Head and Neck Pathology. 2020, 14(1), p. 283-289                                                                           |
| Version Type | AM                                                                                                                         |
| URL          | <a href="https://hdl.handle.net/11094/98835">https://hdl.handle.net/11094/98835</a>                                        |
| rights       |                                                                                                                            |
| Note         |                                                                                                                            |

*The University of Osaka Institutional Knowledge Archive : OUKA*

<https://ir.library.osaka-u.ac.jp/>

The University of Osaka

Fig. 1



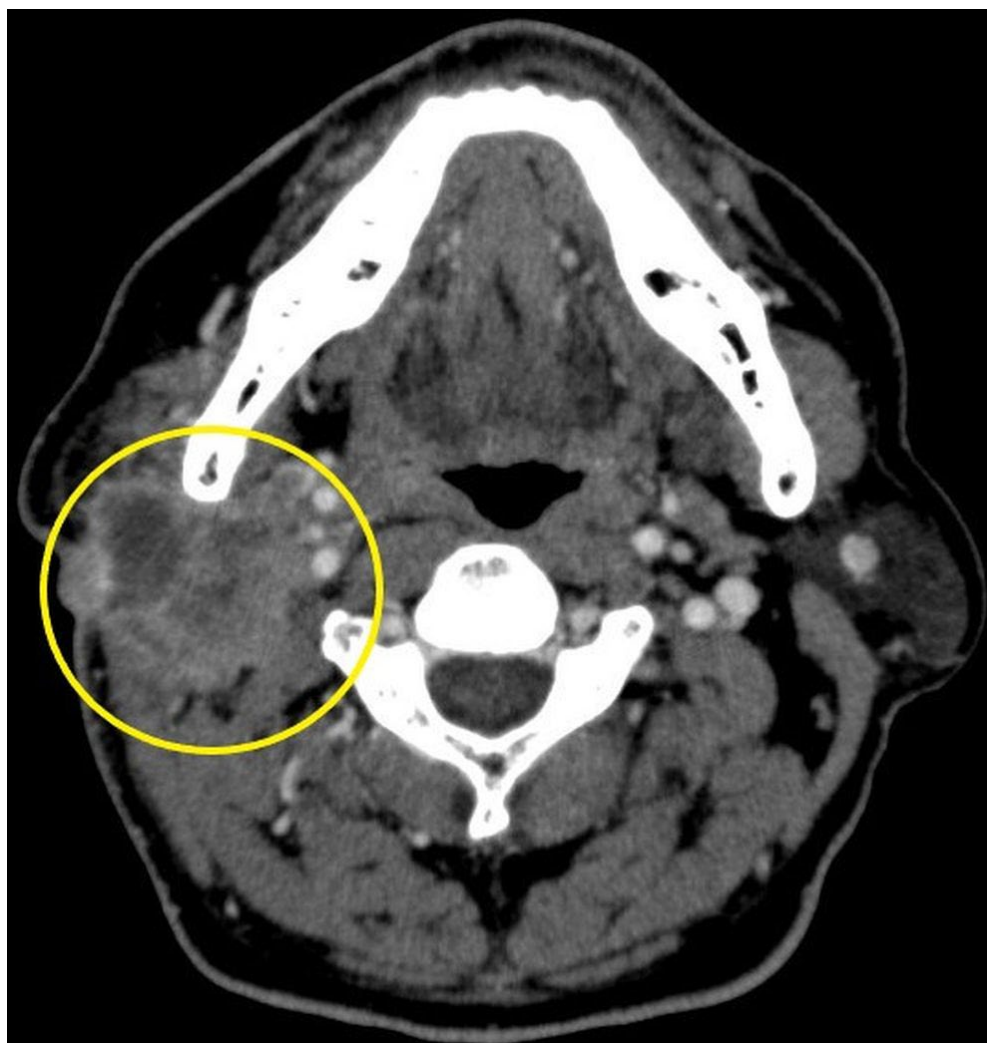

Fig. 2a

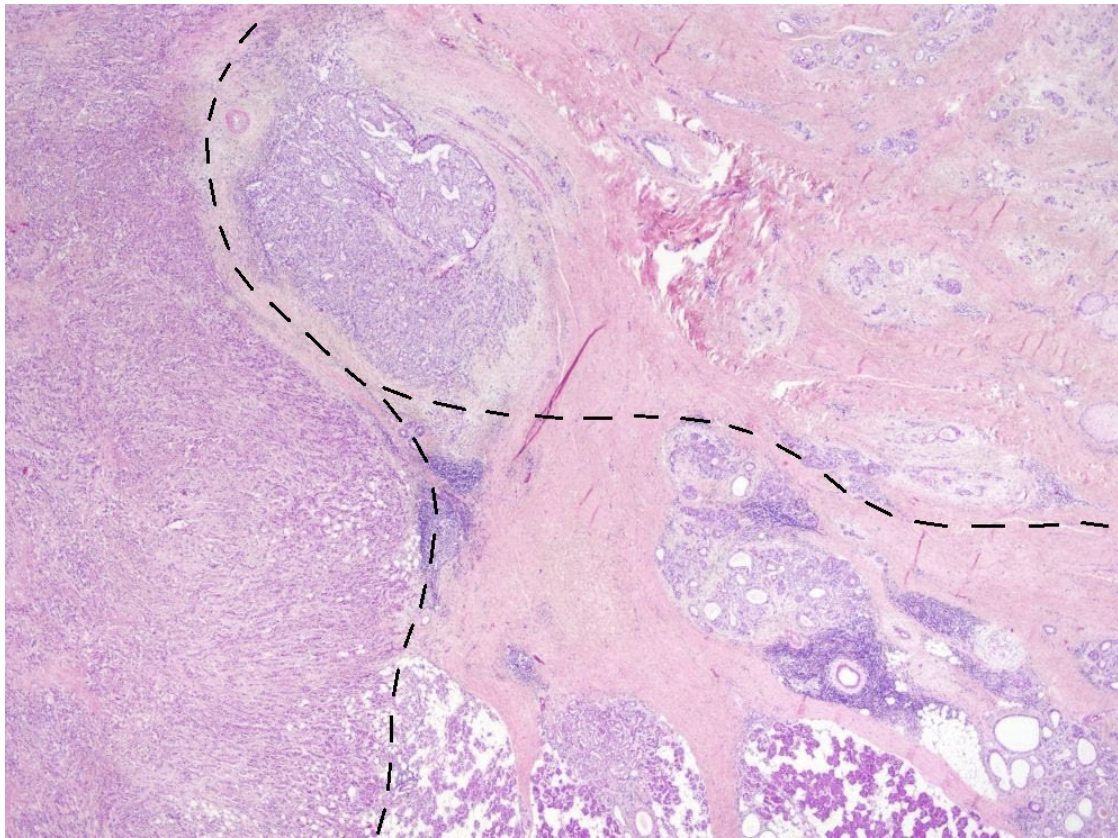

Fig. 2b

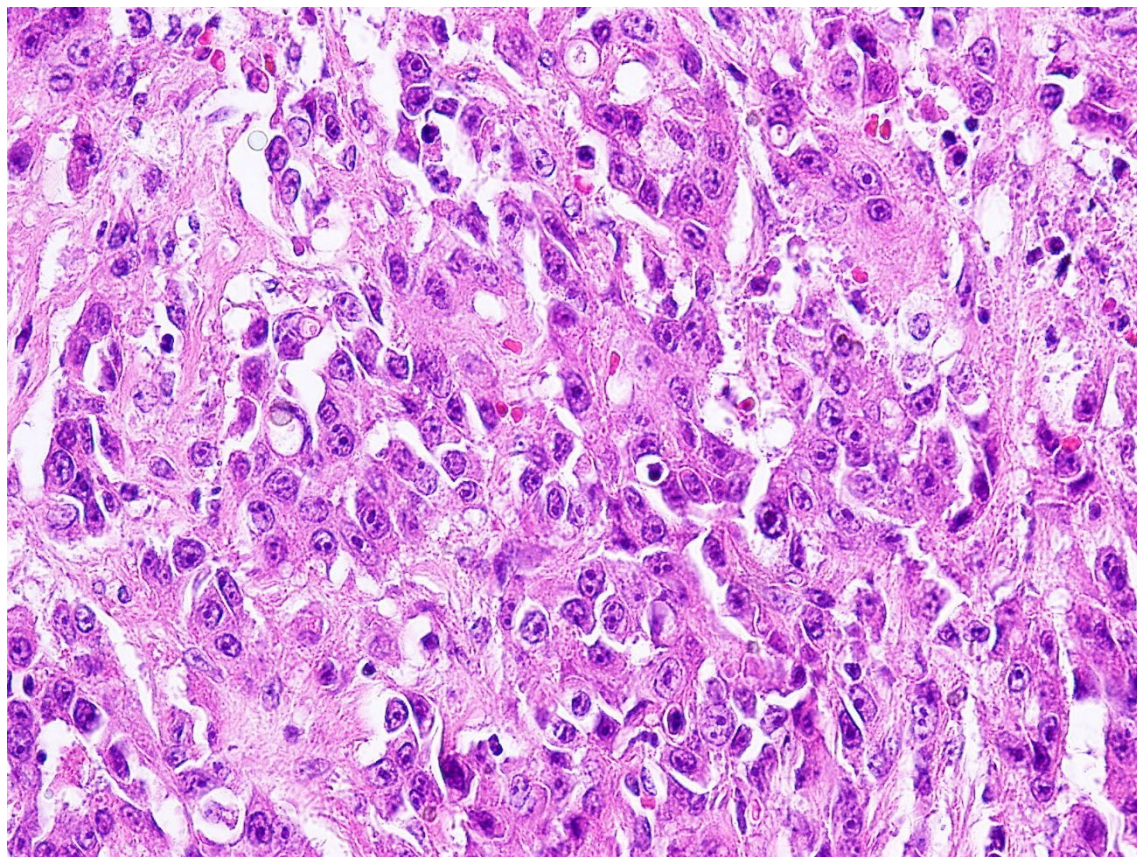

Fig. 2c

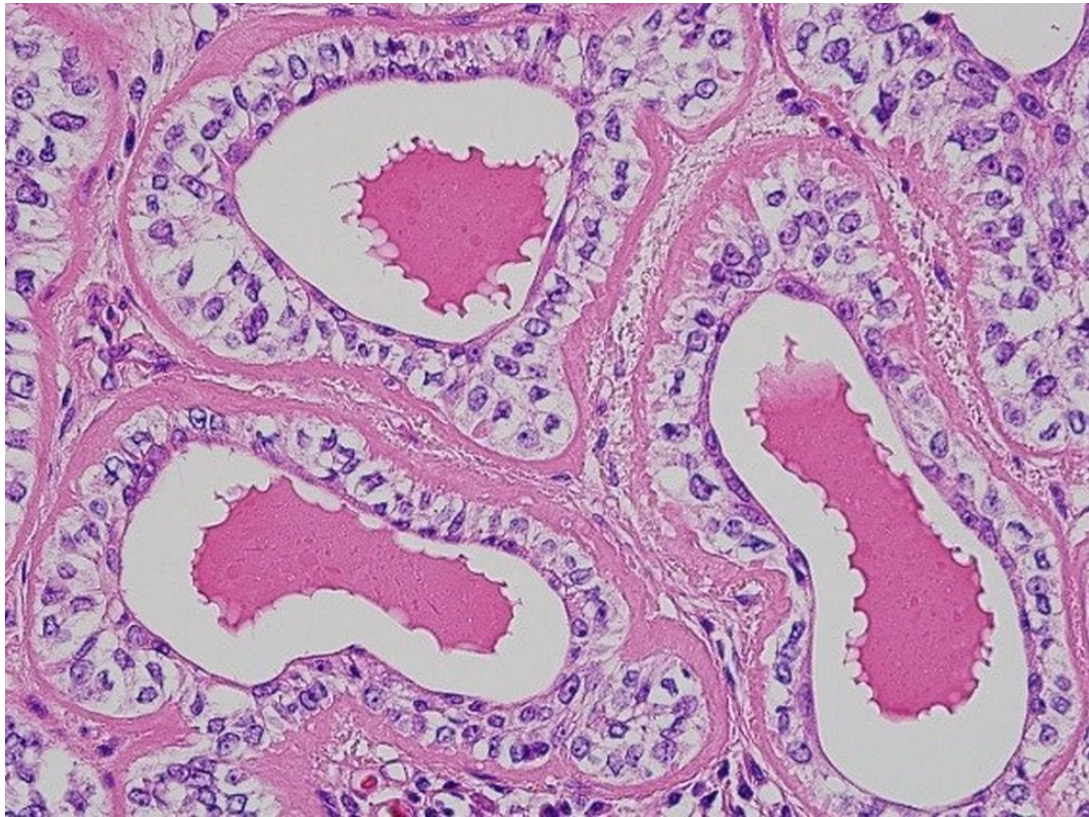

Fig. 2d

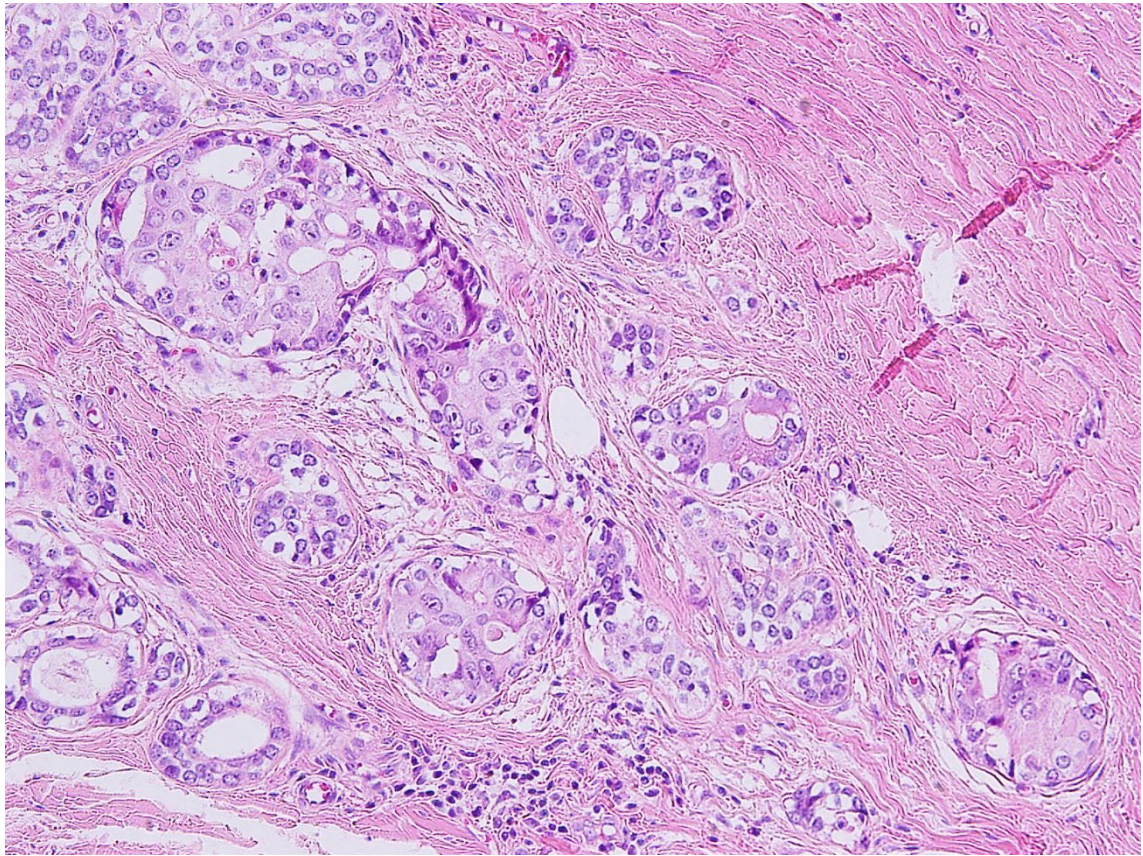

Fig. 3a

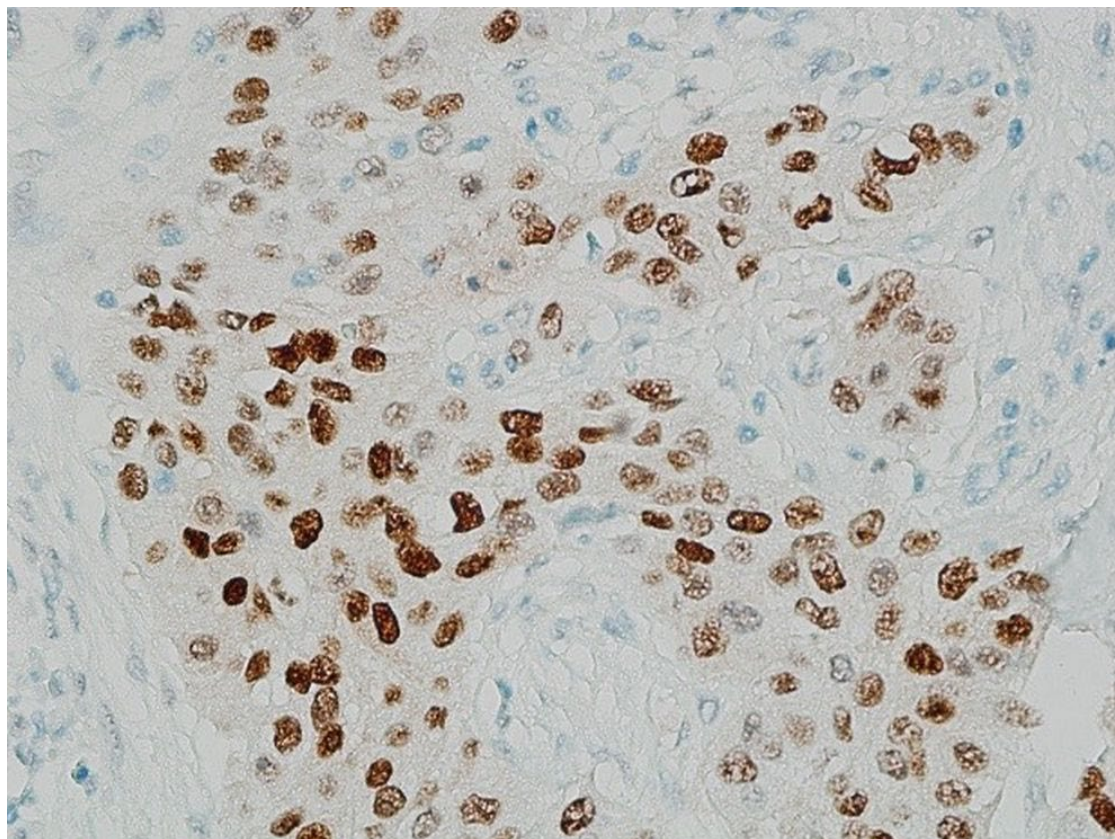

Fig. 3b

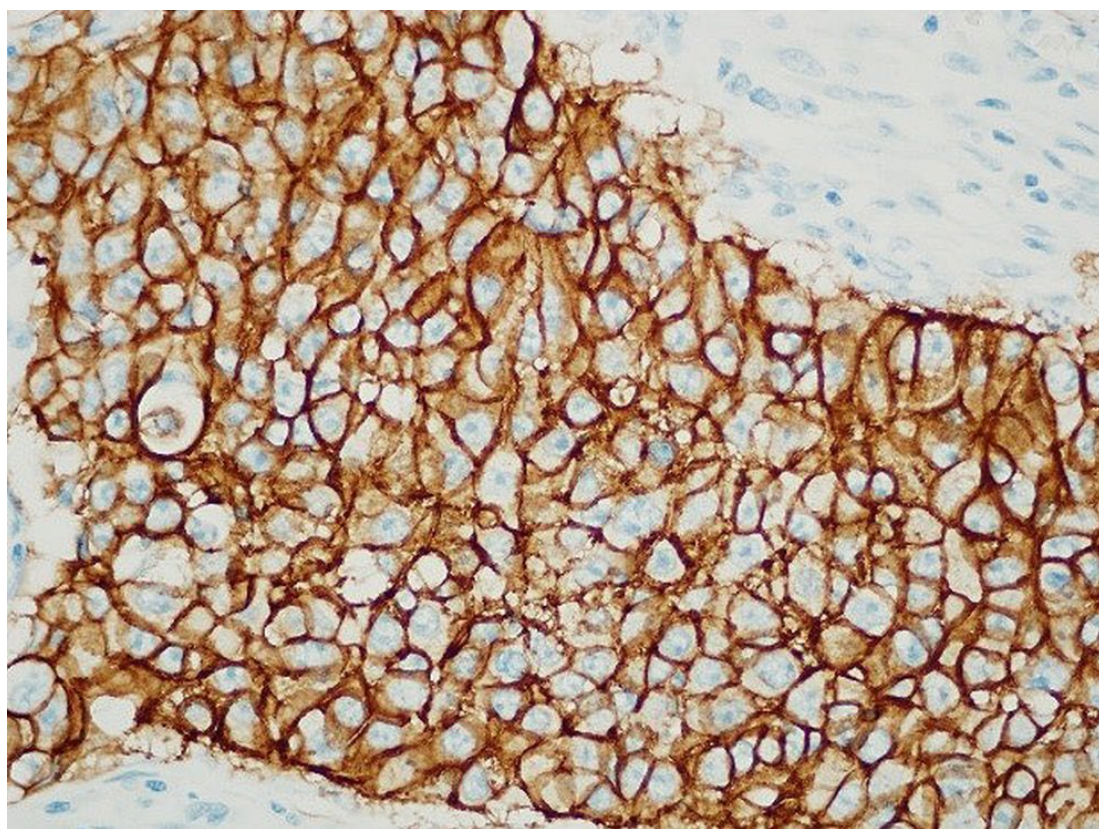

Fig. 3c

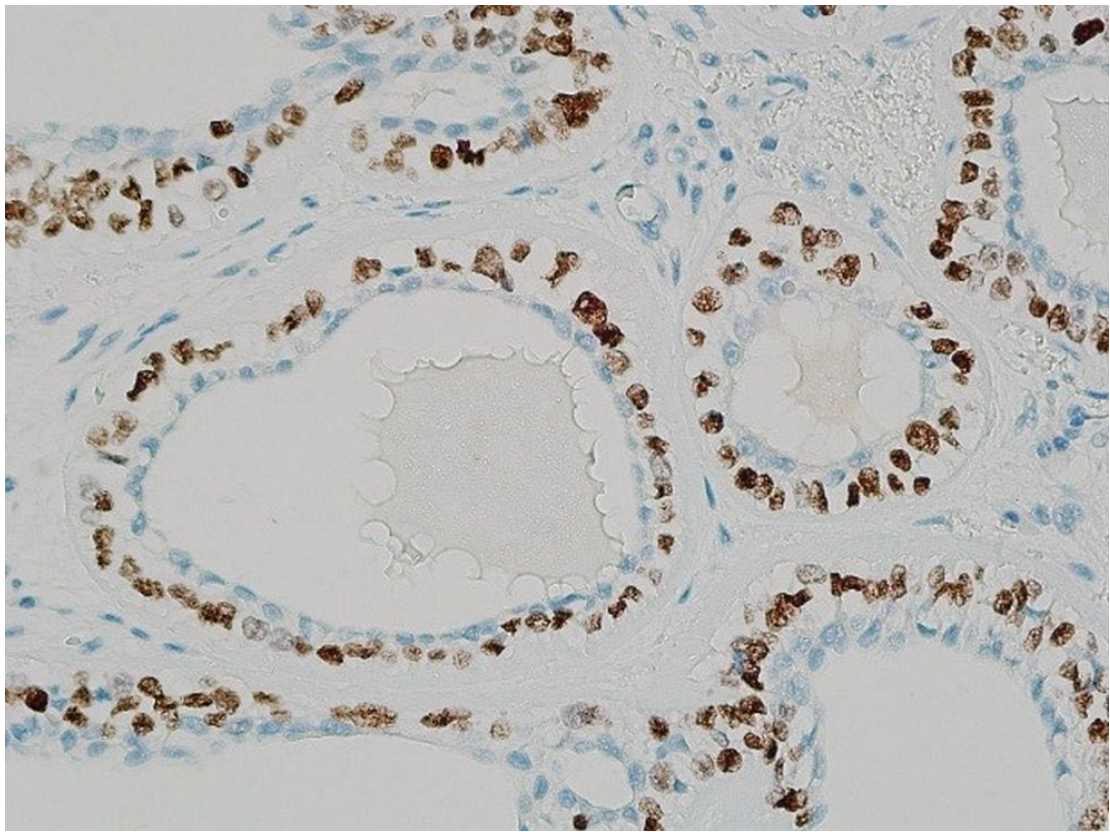

Fig. 3d

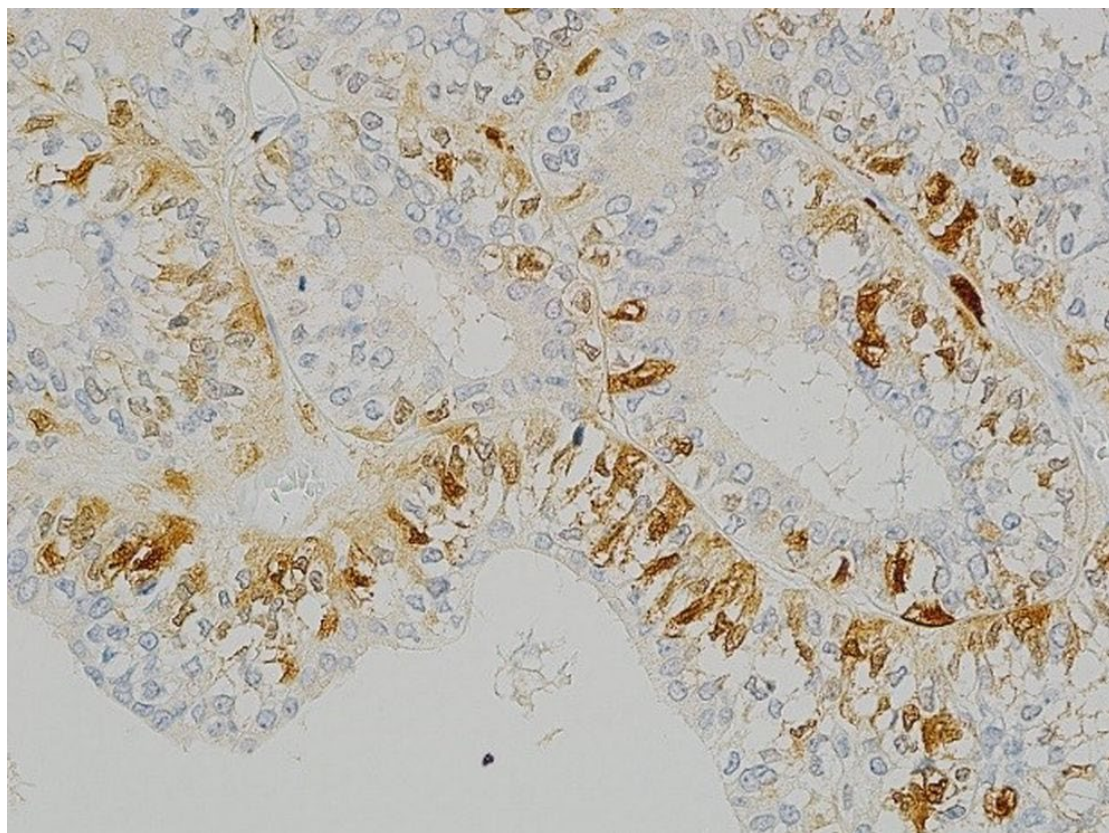

Fig. 3e

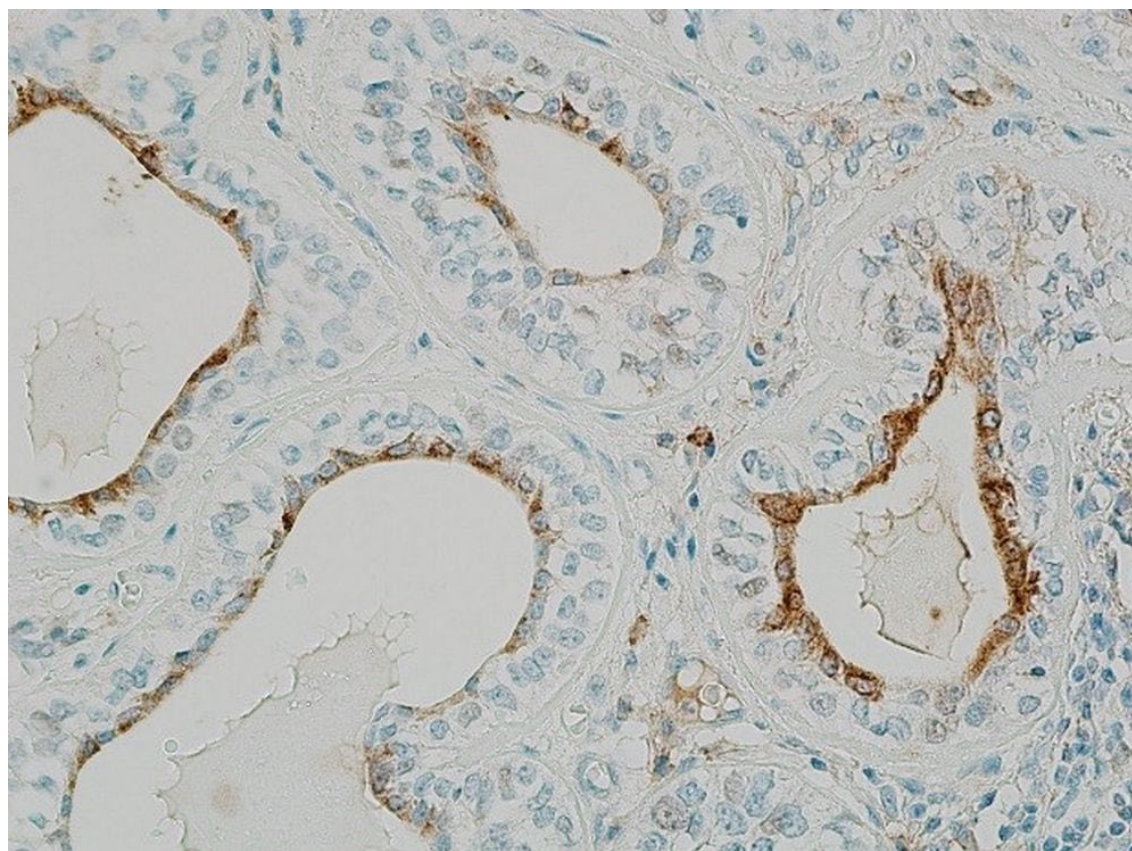

Fig. 3f

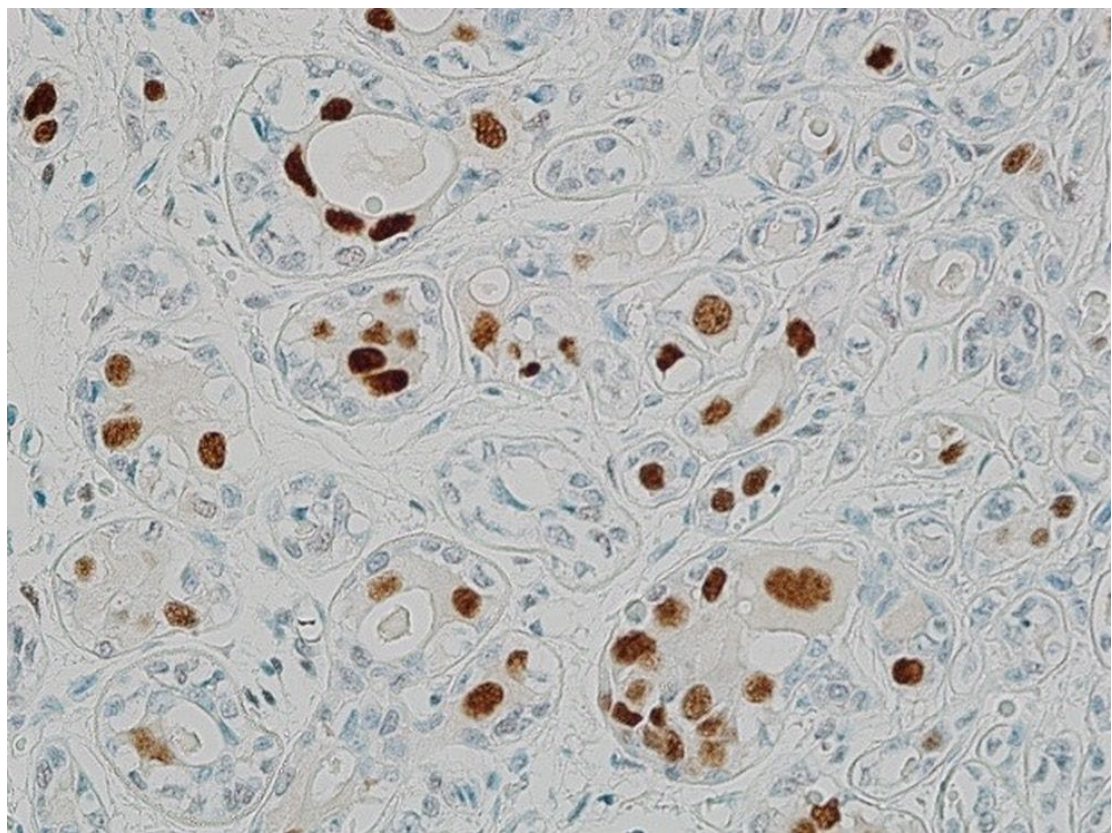

Fig. 3g

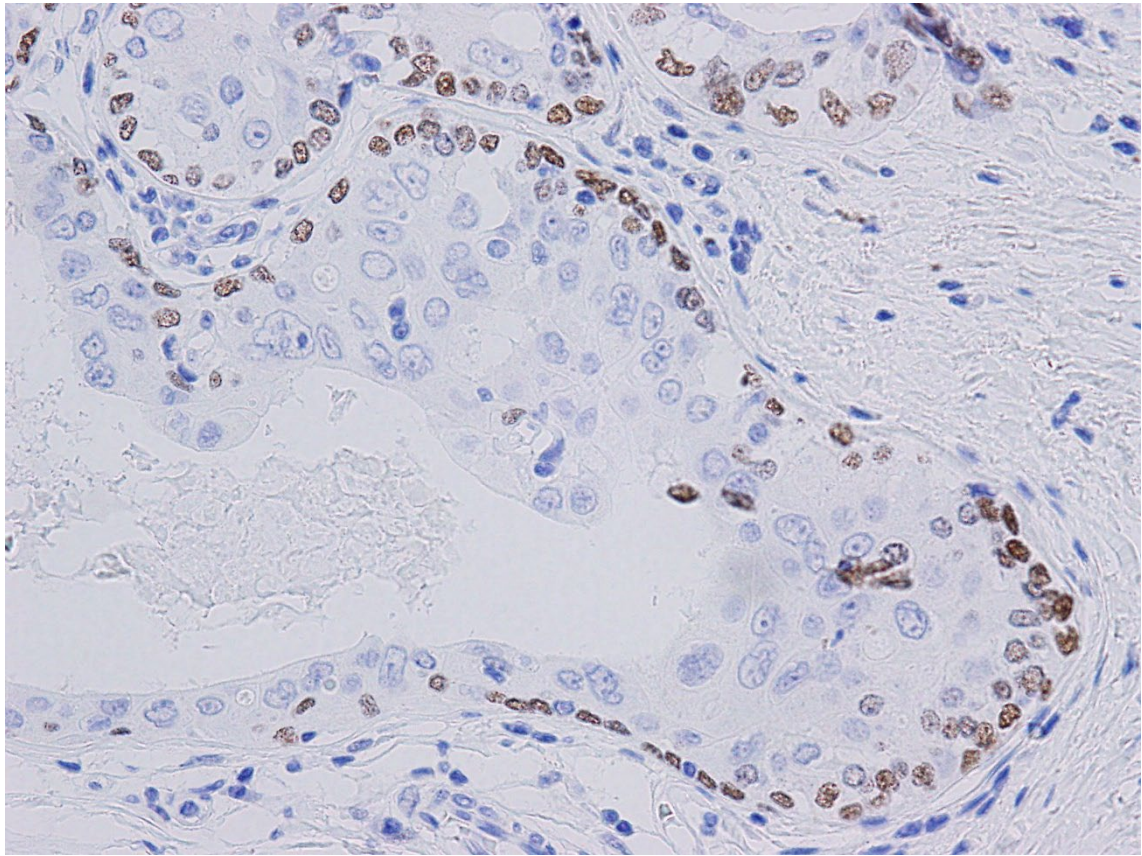

Fig. 3h

